CEFAE ANATOMIA

ALUMNO: _____

Dr. Martin Adrian Ponce Nava

Ponle Sus respectivos Nombres:







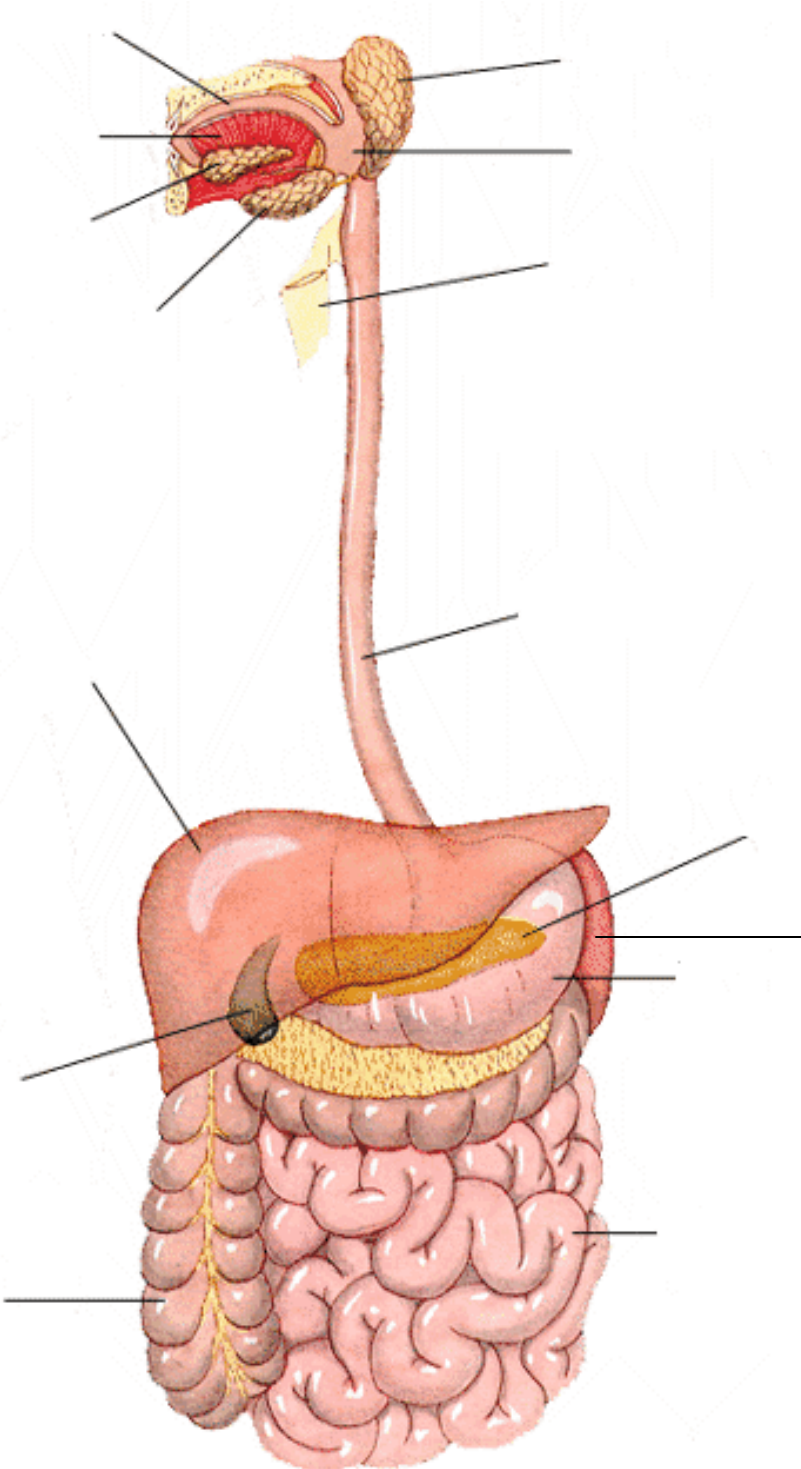

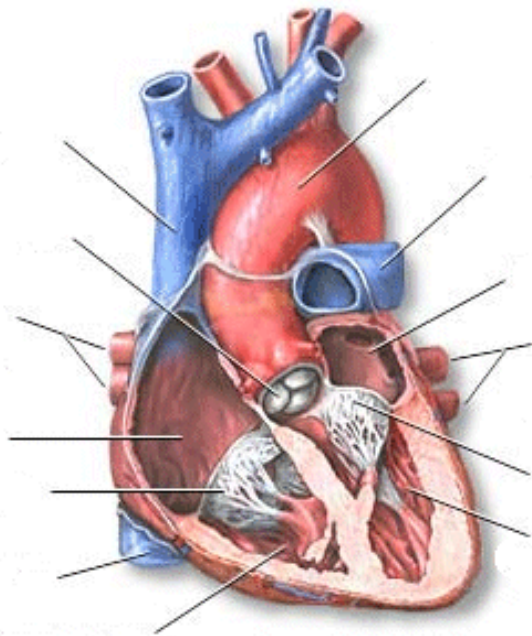

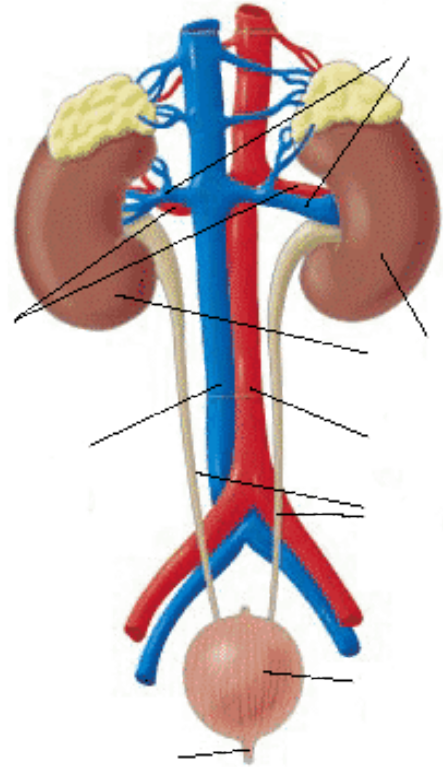

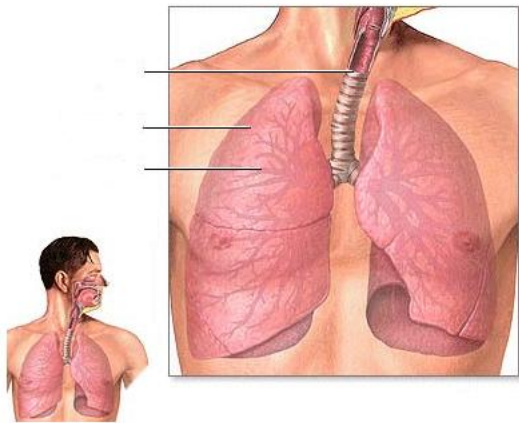

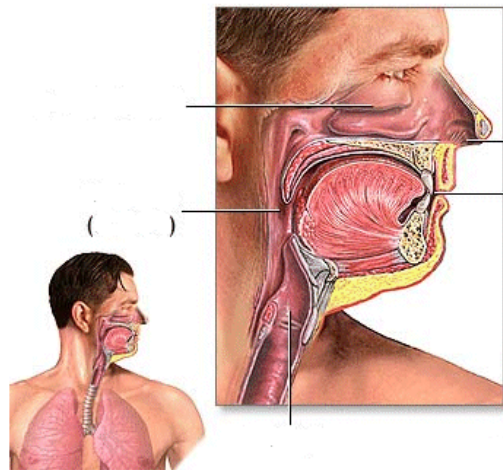

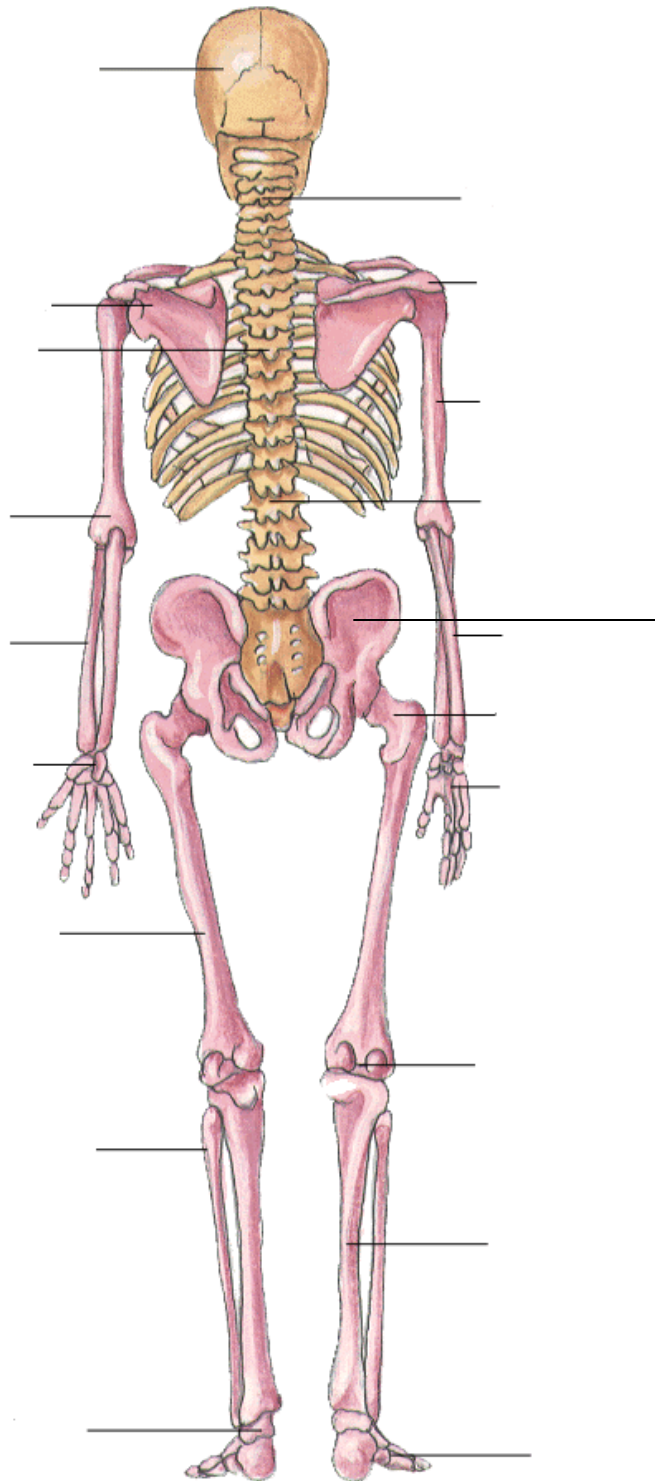

Visión posterior